(a) Small, cold orogen



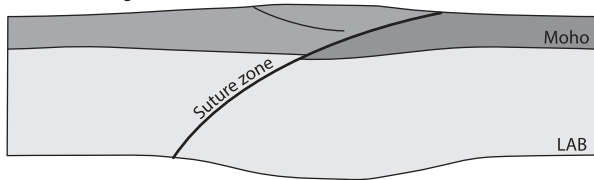

(b) Large, warm orogen



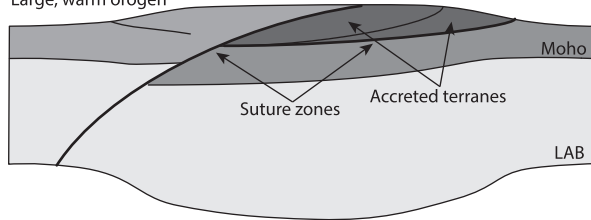

(c) Suture reactivation dominates rift



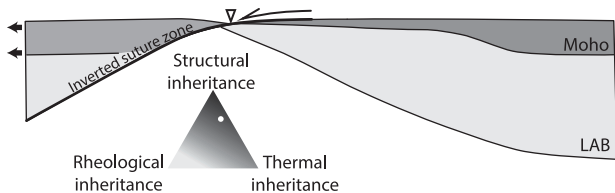

(d) Ductile deformation dominates rift

